

タイトル	Comparison between the location and the histomorphological/immunohistochemical characteristics of noninvasive neoplasms of the ampulla of Vater
別タイトル	非浸潤性十二指腸乳頭部腫瘍の病変の局在と組織形態学的、免疫組織学的特徴との関連
作成者（著者）	山本, 慶郎
公開者	東邦大学
発行日	2015.03
掲載情報	東邦大学大学院医学研究科 博士論文. 63.
資料種別	学位論文
内容記述	主査：前谷容 / タイトル：Comparison between the location and the histomorphological/immunohistochemical characteristics of noninvasive neoplasms of the ampulla of Vater / 著者：Yoshiro Yamamoto, Tetsuo Nemoto, Yoichiro Okubo, Yasuhiro Nihonyanagi, Takao Ishiwatari, Kensuke Takuma, Naobumi Tochigi, Naoki Okano, Megumi Wakayama, Yoshinori Igarashi, Kazutoshi Shibuya / 掲載誌：Human Pathology / 巻号・発行年等：45(9):1910 1917, 2014 / 本文ファイル：査読後原稿
著者版フラグ	ETD
報告番号	32661甲第759号
学位授与年月日	2015.03.24
学位授与機関	東邦大学
DOI	info:doi/10.1016/j.humpath.2014.05.013
メタデータのURL	<a href="https://mylibrary.toho.u.ac.jp/webopac/TD63997115">https://mylibrary.toho.u.ac.jp/webopac/TD63997115</a>

Non-invasive ampullary neoplasm

Comparison between the Location and the Histomorphological/Immunohistochemical

Characteristics of Non-Invasive Neoplasms of the Ampulla of Vater

Yoshiro Yamamoto, M.D.<sup>a,b</sup>, Tetsuo Nemoto, M.D., Ph.D.<sup>a,\*</sup>, Yoichiro Okubo, M.D.,  
Ph.D.<sup>a</sup>, Yasuhiro Nihonyanagi, M.D.<sup>a</sup>, Takao Ishiwatari, M.D.<sup>a</sup>, Kensuke Takuma, M.D.,  
Ph.D.<sup>b</sup>, Naobumi Tochigi, M.D., Ph.D.<sup>a</sup>, Naoki Okano, M.D., Ph.D.<sup>b</sup>, Megumi Wakayama,  
M.D., Ph.D.<sup>a</sup>, Yoshinori Igarashi, M.D., Ph.D.<sup>b</sup>, and Kazutoshi Shibuya, M.D., Ph.D.<sup>a</sup>

<sup>a</sup>Department of Surgical Pathology, Toho University School of Medicine, Ota-ku, Tokyo

143-8541, Japan

<sup>b</sup>Division of Gastroenterology and Hepatology, Department of Internal Medicine, Toho

University Omori Medical Center, Ota-ku, Tokyo 143-8541, Japan.

Keywords: ampulla of Vater; non-invasive; endoscopic papillectomy; location; histology

Conflicts of Interest and Sources of Funding: KS received research grants from Pfizer, Inc.,

Janssen Pharmaceutical K.K., Dainippon Sumitomo Pharma Co., Astellas Pharma Inc., Taiho

Pharmaceutical Co., and POLA-Pharma, Inc. The remaining authors declare that they have no

competing interests. This work was supported by the Health Science Research Grants for

## Non-invasive ampullary neoplasm

Research on Emerging and Re-Emerging Infectious Diseases (H25-Shinkou-Ippan-006 and H23-Shinkou-Ippan-018) to KS from the Ministry of Health, Labor and Welfare of Japan, a grant to KS from the Strategic Basis on Research Grounds for Non-governmental Schools at Heisei 20th, the Strategic Research Foundation Grant-Aided Project for Private Schools at Heisei 23rd, and KAKENHI to YO (#24790364) from the Ministry of Education, Culture, Sports, Science, and Technology of Japan, Toho University Project Grant #23-19, 21 and 28, #24-11, 16, 27 and 28, and #25-33, a grant from the Yokohama Foundation for Advancement of Medical Science to YO, Dr. Yanase's grant from Toho University Medical School to YO, and a Kurozumi Medical Foundation grant to NT.

\*Correspondence: Tetsuo Nemoto, Department of Surgical Pathology, Toho University School of Medicine, 6-11-1, Omori-Nishi, Ota-ku, Tokyo 143-8541, Japan. Tel: +81-3-3762-4151, Fax: +81-3-3767-1567, E-mail: [tetsuo.nemoto@med.toho-u.ac.jp](mailto:tetsuo.nemoto@med.toho-u.ac.jp)

**[Abstract]**

In order to determine useful factors when selecting an appropriate procedure for non-invasive ampullary neoplasia, we investigated the relationship between the location and the histomorphological/immunohistochemical characteristics of 56 non-invasive ampullary neoplasms obtained by endoscopic papillectomy (EP).

All subjects were classified according to histomorphology and location of neoplasms, and we evaluated the characteristics of each classified group using complementary immunohistochemical procedures. The CK20-positive rates of each location type were also evaluated.

Subjects presented with 52 intestinal-type adenomas (low:high grade, 32:20) and 4 non-invasive pancreatobiliary papillary neoplasms (low:high grade, 1:3). Twenty-seven periampullary (peri-AMP)-type tumors and 23 extended-type tumors comprised the intestinal type, and the intra-ampullary (intra-AMP)-type was composed of four pancreatobiliary and two intestinal histomorphological types. The CK20-positive rates of these three location types differed significantly (peri-AMP type:  $50.6 \pm 21.0\%$ ; extended type:  $35.4 \pm 18.6\%$ ; intra-AMP type:  $6.9 \pm 6.3\%$ ). The CK20-positive rate for intestinal-type tumors of the intra-AMP location type was lower than that of the peri-AMP location type. Intestinal-type tumors without CDX2 expression included extended and intra-AMP types, which are tumors that may show positive vertical margins when EP is performed.

## Non-invasive ampullary neoplasm

In this study, we found that an understanding of pancreatobiliary-type histology is an important aspect for the investigation of tumors involving the common channel of the ampulla. Furthermore, immunostaining of CDX2 and CK20 provides beneficial information if considering whether to perform an EP.

## **[1. Introduction]**

Since endoscopic papillectomy (EP) has become a common procedure involving minimally invasive treatment of epithelial neoplasia in the ampulla of Vater, pathologists have evaluated the early stages of the disease. Determinations concerning the location of the disease and whether it involves the common channel of the ampulla should be important when selecting an appropriate management procedure, particularly in cases showing a significant burden for a patient when deciding whether to have major surgery because of the extensive invasiveness of the operation.

The complicated anatomical structure of the ampulla of Vater (Figure 1A) consists of the duodenum (ampullo-duodenum), a common channel, the distal inferior bile duct (ampullo-biliary duct), and the distal main pancreatic duct (ampullo-pancreatic duct) [1]. Histologically, the ampullo-duodenum is covered by a small intestinal epithelium, and the common channel, the ampullo-biliary duct, and the ampullo-pancreatic duct are covered by pancreatobiliary duct epithelium. It has been largely accepted that two types of tumors, the intestinal type (IT) and pancreatobiliary type (PBT), are derived from their epithelial counterparts [2,3].

Regarding the tumor location, ampullary neoplasms have been classified on the basis of the following three distinct growth patterns: the periampullary type, intra-ampullary type, and the mixed type [4-6].

## Non-invasive ampullary neoplasm

The tumor location and histomorphological types are thought to be closely associated; however, there have been some discrepant reports, such as PBT tumors that have arisen at the ampullo-duodenum, which should comprise intestinal epithelium [7,8]. This controversy might be largely due to the paucity of reports showing non-invasive neoplasms that have arisen at the expected area, and the neoplasia might be regarded as a lesion retaining the original characteristics of an early stage, which is a hypothesis that has not been sufficiently examined. In order to provide insights into the selection of appropriate procedures for the treatment of non-invasive ampullary neoplasms, we evaluated and examined specimens obtained by EP.

## **[2. Materials and Methods]**

### **2.1. Patients**

Fifty-eight endoscopically resected cases of adenomas or intraepithelial neoplasia of the ampulla of Vater were selected from the records of tumors of the ampulla of Vater at the Toho University Omori Medical Center, Tokyo, Japan, between October 2002 and December 2012. Two cases were excluded in this study because the size of the tumor was very small (< 1 mm) or the tumor was fragmented by artifacts. Cases included 27 men and 29 women with tumors, and the average age of patients was 68.1 years (range: 31–90 years).

### **2.2. Histomorphology**

## Non-invasive ampullary neoplasm

All specimens were fixed with 10% buffered formalin and embedded in paraffin using a standard procedure. For each specimen, 3  $\mu\text{m}$ -thick sections were prepared and used for hematoxylin and eosin (HE) staining and immunohistochemical staining.

All tumors were classified histologically as premalignant lesions using only the HE-stained specimens according to criteria published by the World Health Organization (WHO) classification of tumors of the ampullary region [9]. The tumors were classified into the following 4 groups: “Intestinal type adenoma”, “Noninvasive pancreatobiliary papillary neoplasm with low-grade dysplasia (low-grade intraepithelial neoplasia)”, “Noninvasive pancreatobiliary papillary neoplasm with high-grade dysplasia (high-grade intraepithelial neoplasia)”, and “Flat intraepithelial neoplasia, high grade”.

We regarded the intestinal-type adenoma as the IT tumor, and the non-invasive pancreatobiliary papillary neoplasm as the PBT tumor. Tumors with a mixed pattern were classified according to their predominant component as belonging to the IT or PBT group.

Additionally, tumors were classified as low grade or high grade according to criteria published by the WHO [9].

### **2.3. Location of the tumor**

Non-invasive ampullary neoplasms were classified into three distinct subtypes based on their location (Fig. 1B and C). The following three definitions were employed: 1) the periampullary (peri-AMP) type, in which 75% or more of the tumor exists in the duodenum;



## Non-invasive ampullary neoplasm

2) the intra-ampullary (intra-AMP) type, in which 75% or more of the tumor exists within the ampulla (intra-ampulla); and 3) the extended type, in which the tumor straddles the ampullo-duodenum and the common channel, and does not satisfy definitions for either the peri-AMP or intra-AMP type. The boundary of the ampullo-duodenum and common channel mucosa is an extension line of the sphincter of Oddi.

### **2.4. Immunohistochemistry**

Immunohistochemical staining of the 3- $\mu$ m sections was performed using a Histofine Simple Stain kit (Nichirei Corporation, Tokyo, Japan). The primary antibodies and their working dilutions are shown in Table 1. For the retrieval of CD10, CDX2, MUC1, MUC2, MUC5AC and MUC6, heat treatment in a warm bath at 98°C for 40 minutes in Histofine antigen retrieval solution (Nichirei Corporation) diluted 10 times (pH 9.0) was performed. CK7, CK18, CK19 and CK20 were processed with 0.1% trypsin. Endogenous peroxidase in the section was blocked by incubating sections in 0.1% methanol containing hydroperoxidase, 3,3'-diaminobenzidin was used as the final chromogen, and the nuclei were counterstained with a hematoxylin solution.

Cases showing greater than 10% tumor-cell positivity were regarded as positive, in accordance with Zhou [10].

### **2.5. Measurement of the CK20-positive rate**

A digital image of the entire tumor on a slide with CK20 staining was generated using a

## Non-invasive ampullary neoplasm

10X objective. With the aid of image analysis software (Image J 1.36b, National Institutes of Health, Bethesda, Maryland, USA), all of these images were measured by recording (A) the area of the whole tumor including the lumina, (B) the area of the lumina, and (C) the area containing CK20-positive cells. The CK20-positive rate was calculated as (C) divided by the value of (B) from (A).

### **2.6. Statistical analysis**

Statistical analyses were performed using the Mann-Whitney *U* test, the chi-square test, ANOVA (Bonferroni), and the paired *t*-test as provided by IBM SPSS Statistics software (version 20, Armonk, New York, USA). All tests were 2-sided, and statistical significance was set at  $P < 0.05$ .

### **2.7. Ethics**

This study was approved by the Ethics Committee of the Toho University Omori Medical Center, Tokyo, Japan (No. 24-162).

## **[3. Results]**

### **3.1. Tumor size and histomorphological classification**

The mean size of tumors was 17.7 mm and ranged from 9.0 to 37.0 mm. The histological examination revealed 52 IT adenomas comprising 32 low-grade (Fig. 2A and B) and 20 high-grade cases (Fig. 2C). The remaining 4 cases involved non-invasive pancreatobiliary

## Non-invasive ampullary neoplasm

papillary neoplasms, comprising a low-grade (Fig. 2D and E) and 3 high-grade (Fig 2F) cases. No cases were found with flat intraepithelial neoplasia, signet ring cell carcinoma, or mucinous carcinoma. The mean size of low-grade and high-grade tumors was  $16.6 \pm 5.97$  and  $19.2 \pm 7.11$  mm, respectively. There were no significant differences between histological grade and tumor size (Mann-Whitney *U* test,  $P = 0.180$ , Fig. 3).

### **3.2. Tumor location and histomorphological or clinicopathological / immunohistochemical characteristics**

Table 2 shows a comparison of tumor location and various histomorphological or clinicopathological and immunohistochemical characteristics. The average tumor size of the peri-AMP, extended, and intra-AMP types was  $18.7 \pm 6.1$ ,  $16.1 \pm 6.5$ , and  $18.8 \pm 6.5$  (mm, mean  $\pm$  S.D.), respectively. All location types of the 27 peri-AMP and 23 extended cases were consistent with IT. Among the 6 cases of the intra-AMP type, 4 (66.7%) involved PBT tumors and 2 (33.3%) involved IT tumors. Eleven of the 27 peri-AMP-type cases (40.7%), 8 of the 23 extended-type cases (34.8%), and 4 of the 6 intra-AMP-type cases (66.7%) showed high-grade dysplasia. An extended-type case and an intra-AMP-type case had an additional surgical excision among 11 cases in which tumor extension involved vertical margins obtained by EP. None of the peri-AMP-type cases involved these margins (compared with the extended type and intra-AMP type, chi-square test,  $P < 0.001$  and  $P < 0.001$ , respectively). Patients in an extended-type case and an intra-AMP-type case died due

## Non-invasive ampullary neoplasm

to recurrence of the tumor without additional surgery because of the high risk largely attributed to the advanced age of each patient. Records did not show any patient who had additional surgeries in response to complications due to EP.

Most of the peri-AMP- and extended-type tumors showed positive reactivity for CK20, CDX2, and MUC2, showing rates of 100%, 100%, and 96.3% in the 27 cases of peri-AMP-type tumors, and 95.7%, 82.6%, and 87.0% in the 23 cases of extended-type tumors, respectively. CK20-positive cases of the intra-AMP type were significantly fewer (3 in 6 cases) compared with those of the peri-AMP and extended types (chi-square test,  $P = 0.002$  and  $0.026$ , respectively). All of the IT tumors that were CDX2-negative were either extended or intra-AMP types.

### **3.3. Correlation analysis of histomorphological classification and immunohistochemical characteristics**

Table 3 shows a comparison of the histomorphological classification and immunohistochemical characteristics. CK20, CD10, CDX2, and MUC2 were expressed with a greater positive incidence in histomorphological IT tumors (51 of 52 (98.1%), 41 of 52 (78.8%), 48 of 52 (92.3%), and 48 of 52 (92.3%), respectively). CK20, CD10, and CDX2 showed a significant difference between IT and PBT tumors (chi-square test,  $P < 0.001$ ,  $0.004$  and  $< 0.001$ , respectively). CK7, CK19, MUC5AC, and MUC6 were expressed more positively in histomorphological PBT tumors (3 of 4 (75.0%), 4 of 4 (100%), 4 of 4 (100%),

## Non-invasive ampullary neoplasm

and 3 of 4 (75.0%), respectively), whereas there was no significant difference between IT and PBT tumors.

### **3.4. Correlation analysis of CK20-positive rate and tumor location.**

We examined the CK20-positive rate of the three tumor location types and obtained values of  $50.6 \pm 21.0\%$  for the peri-AMP type,  $35.4 \pm 18.6\%$  for the extended type, and  $6.9 \pm 6.3\%$  for the intra-AMP type. Significant differences were found between the peri-AMP and extended types (Bonferroni,  $P = 0.025$ ), the peri-AMP and intra-AMP types (Bonferroni,  $P < 0.001$ ), and the extended and intra-AMP types (Bonferroni,  $P = 0.007$ ) (Fig. 4).

CK20-positive rates of the ampullo-duodenum and ampullo-common channel in extended-type tumors were  $39.3 \pm 21.4\%$  and  $37.5 \pm 29.8\%$ , respectively. There was no significant difference in rate between these two sites (paired  $t$ -test,  $P = 0.672$ ; Fig. 5).

## **[4. Discussion]**

To elucidate the relationship between location and phenotypic characteristics of epithelial neoplasia developed in the ampullary region, detailed histological and immunohistochemical examinations were carried out using tumors from 56 specimens obtained by EP, all of which comprised epithelial neoplasia in the early clinical stage.

The most important finding of our immunohistological analysis is that a significant difference was found in CK20-positive rate between peri-AMP, extended, and intra-AMP

## Non-invasive ampullary neoplasm

types. In particular, the fact that the CK20-positive rates of 2 cases of IT classified as the intra-AMP type were lower than those of the IT type in other locations suggests they might be isolated from IT tumors developed at the ampullo-duodenal region. This may be explained by the hypothesis that IT tumor that developed from the common channel might have originated from epithelial cells with intestinal metaplasia or pluripotential cells resident in this region. However, the lower positive rate recorded in our study does not explain that the tumor originated from aberrant duodenal epithelium, since tumor arising from mature duodenal epithelial cells must exhibit a higher CK20-positive rate. This explanation may be partially supported by the report of Matsubayashi et al. that the *K-ras* mutation status in ampullary neoplasms is associated with tumors within the mucus metaplastic change [7]. However, further molecular analysis might reveal the relationship between oncogenic mutation and tumor characteristics, such as the difference of CK20 expressions at each location.

Additionally, although a significant difference in CK20-positive rate was also observed between extended and peri-AMP tumors, our detailed observations did not reveal any significant differences in morphology between these 2 types. To clarify whether the CK20-positive rate is affected by the regional microenvironment, we compared the density of CK20-positive cells in the area of each extended-type tumor between areas involving the ampullo-duodenal region and common channel. No significant difference was found for the

## Non-invasive ampullary neoplasm

distribution of CK20-positive cells, which implies that CK20-positive cells are distributed uniformly in the tumors. Therefore, the expression of CK20 in tumor cells may not be affected by the difference of microenvironments where tumor cells proliferate, and this suggests that the CK20-positive rate is determined by a characteristic of the origin of the tumor.

Another important issue that emerges from the present study is that IT tumors without CDX2 expression were found as tumors with a common channel involvement and were classified as extended or intra-AMP types, whereas a large body of IT tumors expressed CDX2, which has been generally accepted as one of the markers of intestinal differentiation [11,12].

Our results concerning the relevance of histomorphological classification and immunohistochemical characteristics agreed with those of previous reports investigating invasive carcinomas and the usefulness of CK20 for the identification of IT tumors [10,13,14,15]. Our findings confirm the high incidence (98.1%) of CK20 expression in IT tumors. However, more than half of the tumors were positive for CK7, MUC5AC, and MUC6, which are ubiquitously expressed in epithelia of bile or the pancreatic tract, gastric foveolar epithelium, and the proper gastric and/or Brunner's gland, respectively. Moreover, the fact that 1 in 4 PBT tumors focally showed positive reactivity for CK20 might also suggest the phenotypic heterogeneity of epithelial neoplasia in this region. This has usually

## Non-invasive ampullary neoplasm

been discussed in relation to “hybrid mucosa” (intermingling of goblet cells and foveolar-like epithelial cells) [16]. The phenotypic heterogeneity demonstrated in our subjects may be because the tumors originated from stem cells distributed over the small intestinal mucosa including the ampulla of Vater. It is known that stem cells have the potency to differentiate into both intestinal and pancreatobiliary cells that can be identified by expression of the Sox9 gene, and give rise to the biliary tree [17,18]. On the other hand, tumors histomorphologically classified as PBT were merely found as the intra-AMP type. This suggests that it is not likely that PBT tumors originated from epithelium of the ampullo-duodenum, although “distended glands” have been proposed as the origin of PBT tumors arising in this region by Suda et al. [8,19]. The presence of “distended glands” may be significant, but our results suggest that epithelia of the gland seldom induce PBT tumors.

Although the present study found no significant relation between histological grade and the size of tumors, no peri-AMP-type tumor involved the vertical margins of EP, which included part of the common channel. This suggests that a peri-AMP-type tumor can be regarded as a good indication for the EP procedure, and it is therefore important to distinguish peri-AMP-type tumors from extended and intra-AMP types.

Our findings therefore demonstrate that IT histology and a high CK20-positive rate can be significant factors in determining whether a tumor is not extending the common channel, which may be shown in a forceps biopsy specimen obtained via an endoscope. On the other



## Non-invasive ampullary neoplasm

hand, a tumor that is either PBT or IT without CDX2 expression suggests involvement with the common channel, whereas a tumor arising in this region essentially has heterogeneous phenotypic characteristics.

Non-invasive ampullary neoplasm

Acknowledgments:

The authors thank Mr. Minoru Shinozaki for his technical assistance.

**[References]**

- [1] Japanese Society of Biliary Surgery. Classification of Biliary Tract Carcinoma, Second English edition. Tokyo, Japan: Kanehara and Co., Ltd.; 2004. p. 5.
- [2] Kimura W, Futakawa N, Yamagata S, et al. Different clinicopathologic findings in two histologic types of carcinoma of papilla of Vater. *Jpn J Cancer Res* 1994;85:161-166.
- [3] Fisher HP, Zhou H. Pathogenesis of carcinoma of the papilla of Vater. *J Hepatobiliary Pancreat Surg* 2004;11:301-309.
- [4] Cubilla AL, Fitzgerald PJ. Surgical pathology aspects of cancer of the ampulla-head-of-pancreas region. *Monogr Pathol* 1980;21:67-81.
- [5] Tasaka K. Carcinoma in the region of the duodenal papilla. A histopathologic study (author's translation). *Fukuoka Igaku Zasshi* 1977;68:20-44.
- [6] Albores-Saavedra J, Henson DE, Klimstra DS. Malignant Epithelial Tumors of the Ampulla. In: Rosai J, Sobin LH, eds. *Tumors of the Gallbladder, Extrahepatic Bile Ducts, and Ampulla of Vater. Atlas of Tumor Pathology, 3rd Series, Fascicle 27.* Washington, DC, USA: Armed Forces Institute of Pathology; 2000. p. 259-316.
- [7] Matsubayashi H, Watanabe H, Yamaguchi T, et al. Differences in mucus and K-ras mutation in relation to phenotypes of tumors of the papilla of Vater. *Cancer* 1999;86:596-607.
- [8] Sonoue H, Suda K, Nobukawa B, et al. Does ampullary carcinoma arise from distended glands in the papilla of Vater? *J Hepatobiliary Pancreat Surg* 2008;15:161-168.

## Non-invasive ampullary neoplasm

- [9] Klimstra DS, Albores-Saavedra J, Hruban RH, Zamboni G. Adenomas and other premalignant neoplastic lesions. In: Bosman FT, Carneiro F, Hruban RH, Theise ND, eds. WHO Classification of Tumours of the Digestive System, 4th Edition. Lyon, France: IARC; 2010. p. 83-86.
- [10] Zhou H, Schaefer N, Wolff M, Fischer HP. Carcinoma of the ampulla of Vater: comparative histologic/immunohistochemical classification and follow-up. *Am J Surg Pathol* 2004;28:875-882.
- [11] Ohike N, Kim GE, Tajiri T, et al. Intra-ampullary papillary-tubular neoplasm (IAPN): characterization of tumoral intraepithelial neoplasm occurring within the ampulla: a clinicopathologic analysis of 82 cases. *Am J Surg Pathol* 2010;34:1731-1748.
- [12] Werling RW, Yaziji H, Bacchi CE, Gown AM. CDX2, a highly sensitive and specific marker of adenocarcinomas of intestinal origin: an immunohistochemical survey of 476 primary and metastatic carcinomas. *Am J Surg Pathol* 2003;27:303-310.
- [13] Morini S, Perrone G, Borzomati D, et al. Carcinoma of the ampulla of Vater: morphological and immunophenotypical classification predicts overall survival. *Pancreas* 2012;42:60-66.
- [14] Chu PG, Schwarz RE, Lau SK, Yen Y, Weiss LM. Immunohistochemical staining in the diagnosis of pancreatobiliary and ampulla of Vater adenocarcinoma: application of CDX2, CK17, MUC1, and MUC2. *Am J Surg Pathol* 2005;29:359-367.

## Non-invasive ampullary neoplasm

- [15] De Paiva Haddad LB, Patzina RA, Penteado S, et al. Lymph node involvement and not the histopathologic subtype is correlated with outcome after resection of adenocarcinoma of the ampulla of Vater. *J Gastrointest Surg* 2010;14:719-728.
- [16] Adsay NV, Ohike N, Tajiri T, et al. Ampullary region carcinomas: definition and site specific classification with delineation of four clinicopathologically and prognostically distinct subsets in an analysis of 249 cases. *Am J Surg Pathol* 2012;36:1592-1608.
- [17] Furuyama K, Kawaguchi Y, Akiyama H, et al. Continuous cell supply from a Sox9-expressing progenitor zone in adult liver, exocrine pancreas and intestine. *Nat Genet* 2011;43:34-41.
- [18] Cardinale V, Wang Y, Carpino G, et al. The biliary tree--a reservoir of multipotent stem cells. *Nat Rev Gastroenterol Hepatol* 2012;9:231-240.
- [19] Suda K, Ootaka M, Yamasaki S, et al. Distended glands or overplacement of ampullary mucosa at the papilla of Vater. *J Hepatobiliary Pancreat Surg* 2004;11:260-265.

**[Figure legends]**

Fig. 1 Structure of the ampulla of Vater and classification of tumor locations.

A, Representation of the ampulla of Vater, which is defined as the region surrounded by the dotted line. Ac, ampullo-common channel; Ab, ampullo-biliary duct; Ap, ampullo-pancreatic duct; Ad, ampullo-duodenum; Ph, head of pancreas; Bi, inferior bile duct; D, duodenum. Fig. 1A is extracted from Classification of Biliary Tract Carcinoma, 2nd edition<sup>1</sup>, with permission.

B, The boundary of the ampullo-duodenum and the common channel mucosa. An extended line of the sphincter of Oddi represents the boundary. The sphincter of Oddi and the duodenal muscularis mucosae are positive for smooth muscle actin (SMA) immunostaining. Immunostaining using anti-SMA antibody as primary antibody with hematoxylin counterstaining. Original magnification:  $\times 40$ .

C, Tumor classification according to location. Peri-AMP type: 75% or more of the tumor exists in the duodenum. Intra-ampullary (intra-AMP) type: 75% or more of the tumor exists within the ampulla (intra-ampulla). Extended type: the tumor straddles the duodenum and the intra-ampulla, and does not satisfy definitions for either the peri-AMP or intra-AMP type.

Fig. 2 Histology of tumors of the ampulla of Vater. A, B and C: intestinal-type tumors. The tumor cells have oval and hyperchromatic nuclei with pseudostratification. D, E and F:

## Non-invasive ampullary neoplasm

pancreatobiliary-type tumors. The epithelial lining consists of cuboidal cells with round nuclei arranged predominantly in a single layer. B and E: histologically low grade. C and F: histologically high grade. Hematoxylin and eosin (A, B, C, D, E and F). The original magnification:  $\times 20$  in A and D, and  $\times 400$  in B, C, E, and F.

Fig. 3 Comparison of size and location between high and low grade tumors. The mean sizes of low-grade and high-grade tumors were  $16.6 \pm 5.97$  and  $19.2 \pm 7.11$  (mm, mean  $\pm$  S.D.), respectively. There were no significant differences between histological grade and tumor size (Mann-Whitney  $U$  test,  $P = 0.180$ ). Bar indicates the mean size.

Fig. 4 Tumor location and the CK20-positive rate. Peri-AMP type:  $50.6 \pm 21.0\%$ ; extended type:  $35.4 \pm 18.6\%$ ; intra-AMP type:  $6.9 \pm 6.3\%$  (mean  $\pm$  S.D.) (Bonferroni: peri-AMP vs. extended,  $P = 0.025$ ; peri-AMP vs. intra-AMP,  $P < 0.001$ ; extended vs. intra-AMP,  $P = 0.007$ ). Bar indicates the S.D.

Fig. 5 Comparison of CK20-positive rates between the ampullo-duodenum and ampullo-common channel in 23 extended-type tumors. There was no significant difference between the two groups (paired  $t$ -test,  $P = 0.672$ ). Bar indicates the S.D.

## Non-invasive ampullary neoplasm

Table 1 The list of immunohistochemical antibodies

Antibodies	Clone	Dilution	Source
CK7	OV-TL-12/30	1:200	DAKO Cytomation, Copenhagen, Denmark
CK18	DC10	1:50	DAKO Cytomation, Copenhagen, Denmark
CK19	RCK108	1:100	DAKO Cytomation, Copenhagen, Denmark
CK20	Ks20.8	1:100	DAKO Cytomation, Copenhagen, Denmark
CD10	56C6	1:80	Leica Microsystems, Newcastle upon Tyne, UK
CDX2	AMT28	1:50	Leica Microsystems, Newcastle upon Tyne, UK
MUC1	Ma695	1:100	Leica Microsystems, Newcastle upon Tyne, UK
MUC2	Ccp58	1:100	Leica Microsystems, Newcastle upon Tyne, UK
MUC5AC	CLH2	1:100	Leica Microsystems, Newcastle upon Tyne, UK
MUC6	CLH5	1:100	Leica Microsystems, Newcastle upon Tyne, UK



Non-invasive ampullary neoplasm

Table 2 Relationship between tumor location and various clinicopathological characteristics

	Peri-AMP	Extended	Intra-AMP	Statistical analysis <sup>a</sup>
Tumor size (mm), (mean ± S.D.)	18.7 ± 6.1	16.1 ± 6.5	18.8 ± 6.5	
Histological grade				
Low grade	16 (59.3%)	15 (65.2%)	2 (33.3%)	
High grade	11 (40.7%)	8 (34.8%)	4 (66.7%)	
Vertical margin				Peri-AMP vs. Extended; <i>P</i> < 0.001, Peri-AMP vs. Intra-AMP; <i>P</i> < 0.001
Negative	27 (100%)	15 (65.2%)	3 (50.0%)	
Positive	0	8 (34.8%)	3 (50.0%)	
Histomorphology				Peri-AMP vs. Intra-AMP; <i>P</i> < 0.001, Extended vs. Intra-AMP; <i>P</i> < 0.001
Intestinal type	27 (100%)	23 (100%)	2 (33.3%)	
Pancreatobiliary type	0	0	4 (66.7%)	
Immunohistochemistry				
CK7	17 (63.0%)	18 (78.3%)	3 (50.0%)	
CK18	21 (77.8%)	15 (65.2%)	1 (16.7%)	Peri-AMP vs. Intra-AMP; <i>P</i> = 0.017
CK19	22 (81.5%)	19 (82.6%)	4 (66.7%)	
CK20	27 (100%)	22 (95.7%)	3 (50.0%)	Peri-AMP vs. Intra-AMP; <i>P</i> = 0.002, Extended vs. Intra-AMP; <i>P</i> = 0.026
CD10	22 (81.5%)	18 (78.3%)	1 (16.7%)	Peri-AMP vs. Intra-AMP; <i>P</i> = 0.008, Extended vs. Intra-AMP; <i>P</i> = 0.019
CDX2	27 (100%)	19 (82.6%)	2 (33.3%)	Peri-AMP vs. Intra-AMP; <i>P</i> < 0.001
MUC1	0	0	1 (16.7%)	
MUC2	26 (96.3%)	20 (87.0%)	4 (66.7%)	
MUC5AC	14 (51.9%)	11 (47.8%)	5 (83.3%)	
MUC6	16 (59.3%)	12 (52.2%)	4 (66.7%)	

Abbreviation: AMP, ampullary

a) Statistical analysis was based on ANOVA (Bonferroni) for continuous variables and chi-square test for categorical variables.

## Non-invasive ampullary neoplasm

Table 3 Relationship between histomorphological classification and immunohistochemical expression (chi-square test)

	Intestinal type (n = 52)	Pancreatobiliary type (n = 4)	<i>P</i> value
CK7	35 (67.3%)	3 (75.0%)	0.811
CK18	36 (69.2%)	1 (25.0%)	0.210
CK19	40 (76.9%)	4 (100%)	0.651
CK20	51 (98.1%)	1 (25.0%)	< 0.001
CD10	41 (78.8%)	0	0.004
CDX2	48 (92.3%)	0	< 0.001
MUC1	0	1 (25.0%)	0.093
MUC2	48 (92.3%)	2 (50.0%)	0.072
MUC5AC	26 (50.0%)	4 (100%)	0.158
MUC6	29 (55.8%)	3 (75.0%)	0.822

# Non-invasive ampullary neoplasm

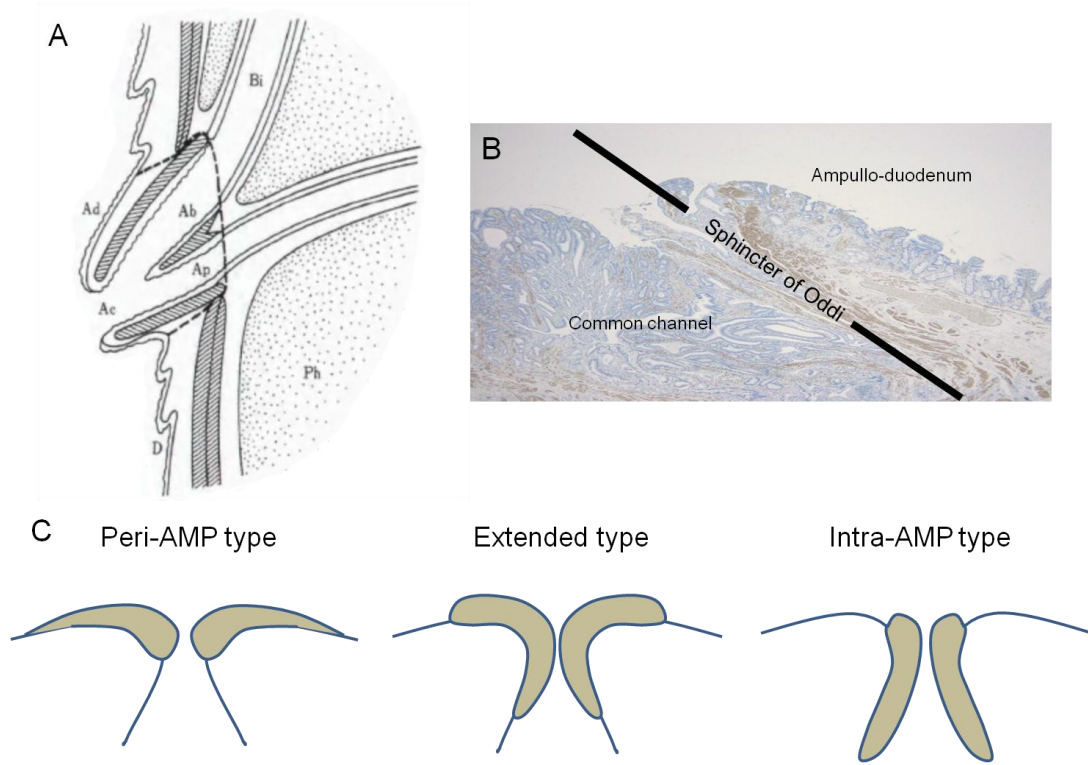

Fig 1

Non-invasive ampullary neoplasm

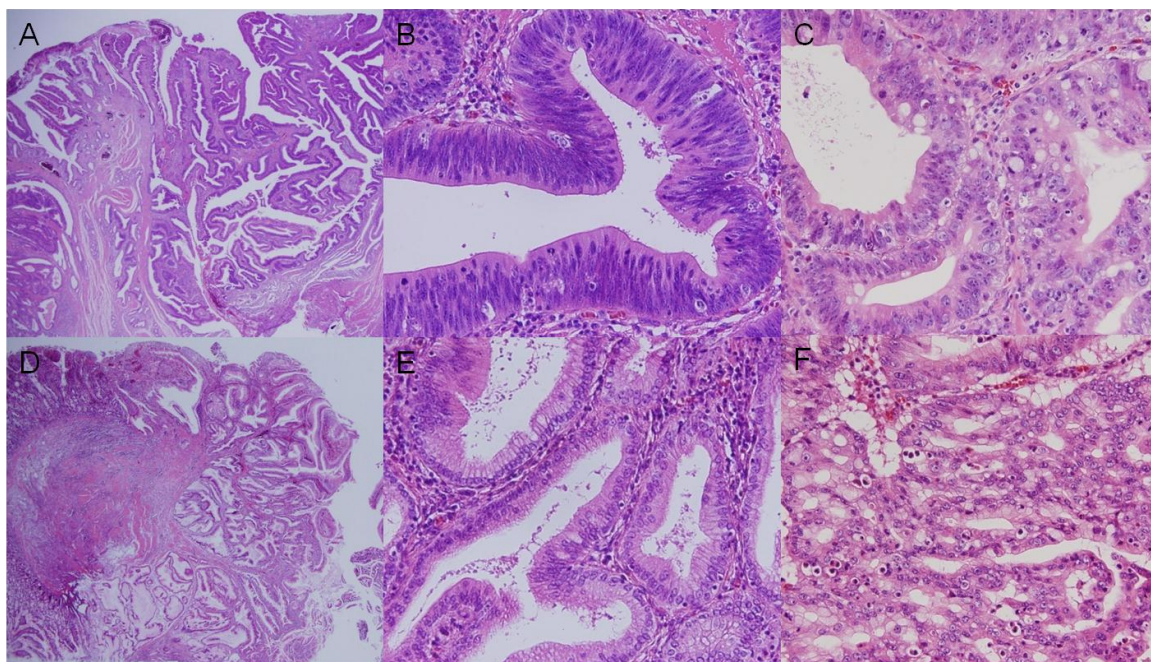

Fig 2

Non-invasive ampullary neoplasm

Tumor size (mm)

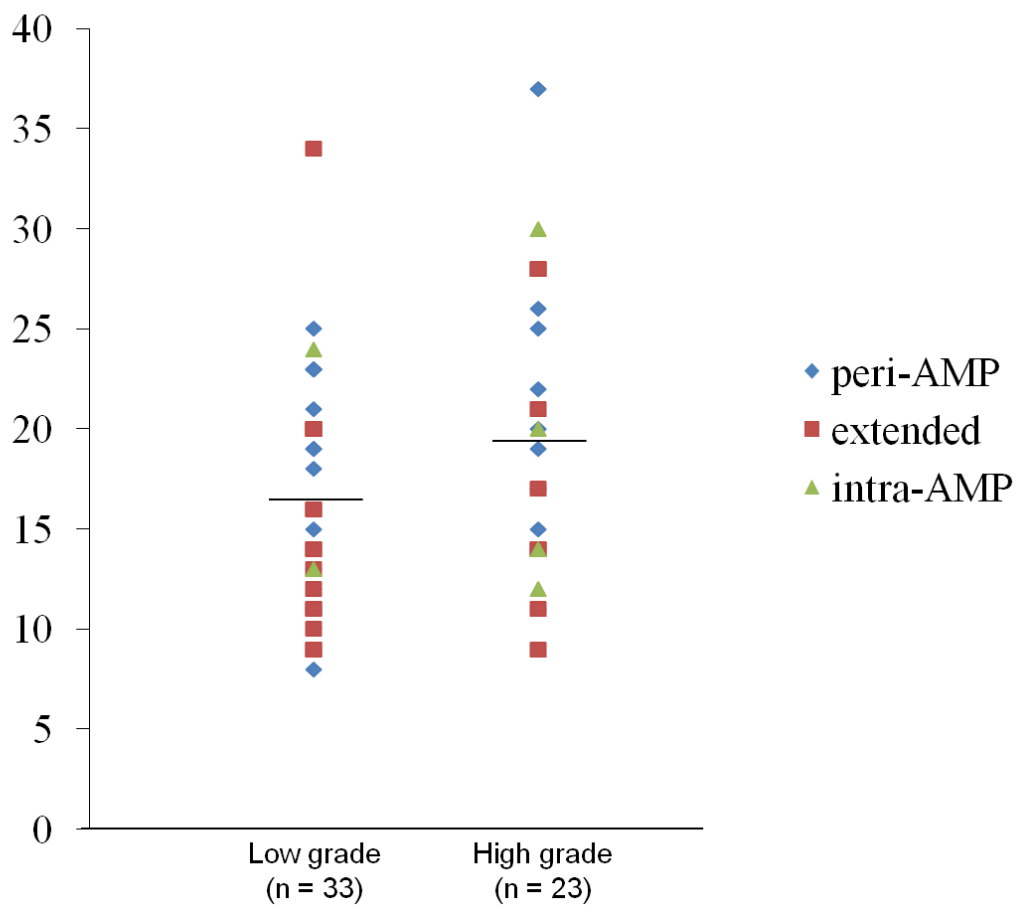

Fig 3

Non-invasive ampullary neoplasm

CK20-positive rate (%)

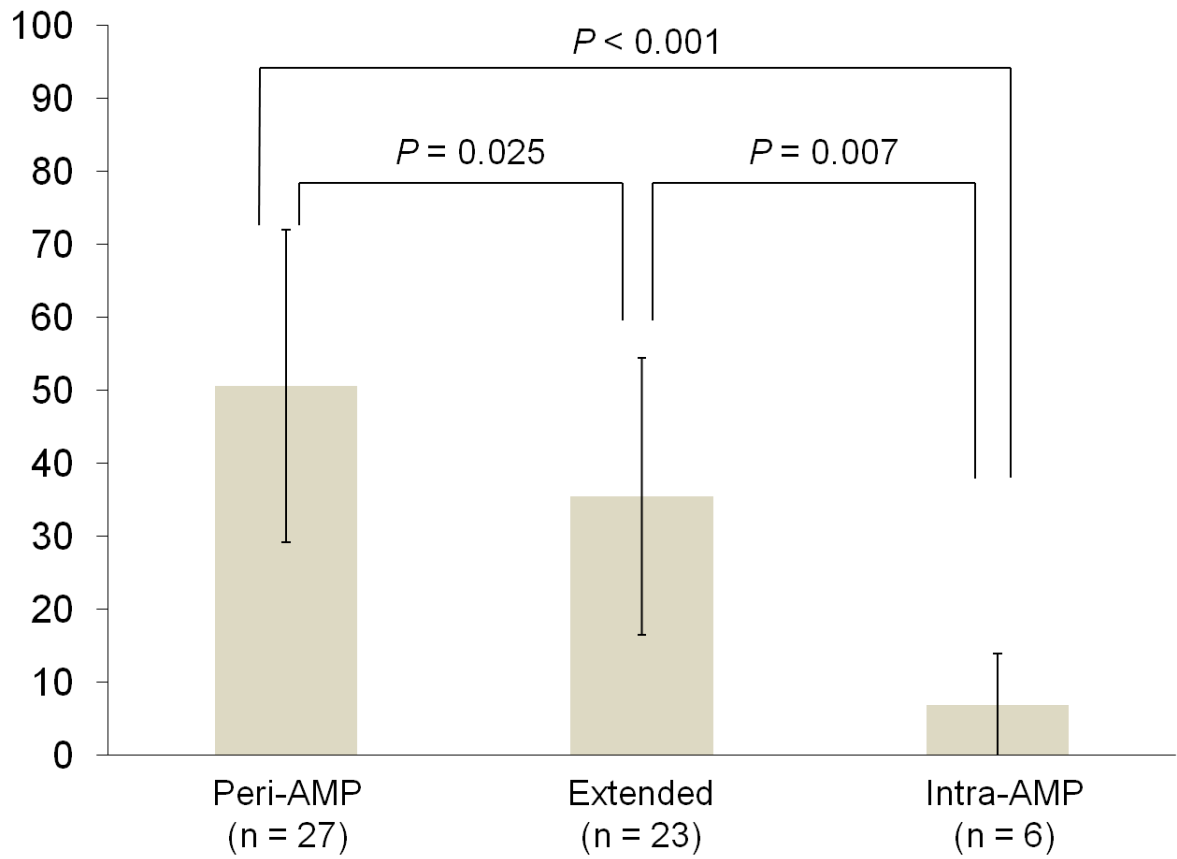

Fig 4

Non-invasive ampullary neoplasm

CK20 -positive rate (%)

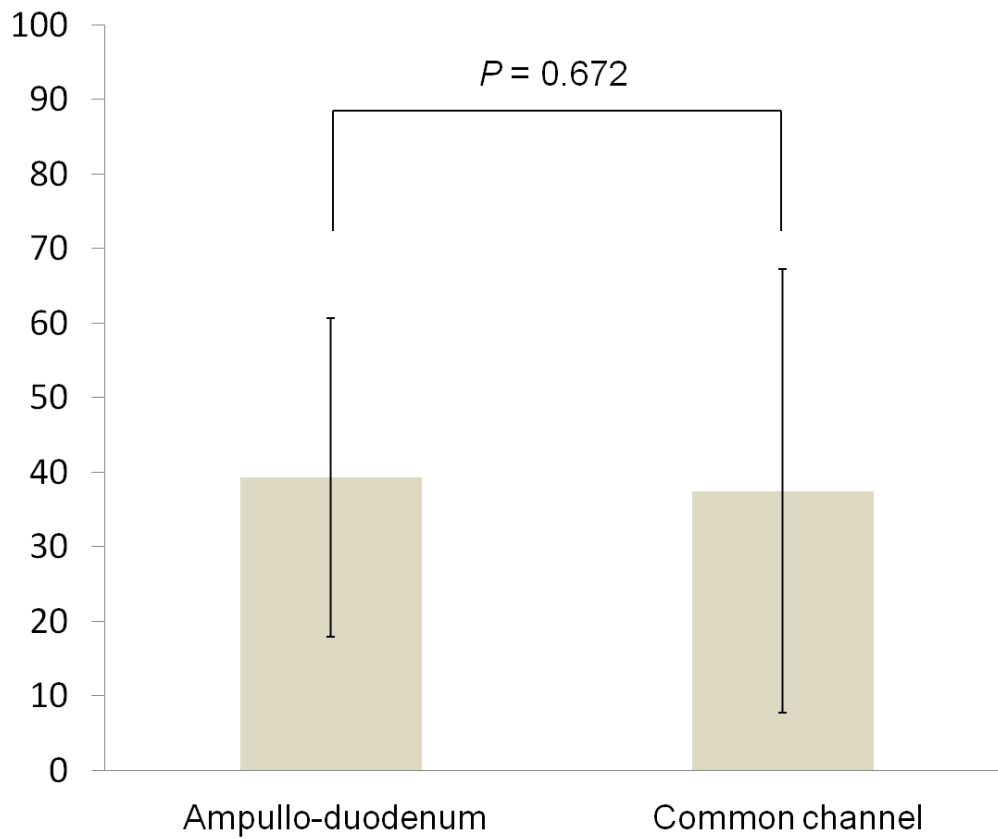

Fig 5